

# Journal of Basic and Clinical Veterinary Medicine

2022; 3(1): 27-32

Official Journal of Veterinary Faculty of Islamic Azad University Urmia Branch

Journal Homepage: jbcvm.iaurmia.ac.ir

## Case Report

# Sebaceous gland adenoma in an ovariohysterectomized female mixed-breed dog

#### Abdolrasoul Namjou\*, Sana Sadat-Afzal

Department of Pathobiology, Faculty of Veterinary Medicine, Shahrekord Branch, Islamic Azad University, Shahrekord, Iran

## ARTICLE INFO

Received: 3 March 2022 Accepted: 12 September 2022 DOI:10.30495/jbcvm.2022.1955741.1021

#### KEYWORDS:

Histopathology Sebaceous gland neoplasms Basaloid cell Excisional biopsy

#### ABSTRACT

Sebaceous gland neoplasms are one of the cutaneous neoplasms in the canine. A 5-year-old ovary hysterectomy female, mixed breed terrier was referred to veterinary clinic of the Islamic Azad University, Shahrekord Branch due to a mass in the head area. The morphological characteristics of the lesion revealed an encapsulated, round, solitary yellowish-white mass, relatively soft consistency with an approximate diameter of 9 mm in the right midline the forehead and calvarium area with minor hair loss. Next, a complete excisional biopsy was done for pathology diagnosis. After dehydration, clearing and impregnated with paraffin, a tissue sample was stained with Hematoxylin and Eosin method. The microscopic characteristics of the tumor mass showed two different cell types, including mature sebaceous gland cells with vacuolated cytoplasm and small hyperchromic nucleus, and several rows of basaloid cells around sebaceous glands without mitotic division that were not adjacent to hair follicles. Inside several follicles, sections of the middle parts of demodex's body were observed. Our report is a unique example of sebaceous adenoma with infection of hair follicles with demodex mites in an ovariohysterectomy in female dog.

آدنوم غده سباسه در یک سگ ماده اورایوهیسترکتومی شده نژاد مخلوط عبدالرسول نامجو<sup>ا\*</sup>، سنا سادات افضل <sup>ا</sup> ا گروه پاتوبیولوژی، دانشکده دامپزشکی، دانشگاه آزاد اسلامی، واحد شهرکرد، ،شهرکرد، ایران

#### حكيده

ETERINAR

نئوپلاسمهای غدد سباسئوس بهعنوان یکی از نئوپلاسمهای پوستی در سگ هستند. یک قلاده سگ ماده اواریوهیسترکتومی شده ۵ ساله، نژاد تریر آمیخته با مشخصات مورفولوژیک تودهی زیر پوستی محصور، مدور، منفرد به رنگ سفید مایل به زرد، قوام نسبتا نرم و با قطر تقریبی ۹ میلی متر در حد واسط سمت راست منطقه پیشانی و کارواریوم با موریختگی خفیف به کلینیک دانشکده دامپزشکی دانشگاه آزاد اسلامی واحد شهرکرد ارجاع داده شد. سپس به روش جراحی بصورت کامل جهت تشخیص آسیب شناسی برداشته و در داخل فرمالین بافر ۱۰ درصد قرار گرفت. پس از مراحل آب گیری، شفاف سازی و آغشتگی با پارافین، به روش رنگ آمیزی با هماتوکسیلین و ائوزین رنگ آمیزی شد. مشخصات میکروسکوپیک توده توموری دو نوع سلول مختلف شامل سلول های غدد سباسوس بالغ با سیتوپلاسم واکوئله و هسته کوچک هیپرکروم و چند ردیف سلول های بازالوئید سل در پیرامون لبولهای سباسئوس بدون تقسیم میتوز که با فولیکول های مو ارتباط نداشت را نشان داد. در داخل چند فولیکول مقاطعی از اجزاء میانی بدن دمودکس مشاهده شد. گزارش ما یک نمونه منحصر به فرد از سباسئوس آدنوما با آلودگی فولیکولهای مو با مایت دمودکس در یک سگ ماده عقیم شده است. **واژه های کلیدی:** هیستوپاتولوژی، نئوپلاسم های غده سباسه، سلول بازالوئید ، برداشت کامل نمونه

\* Corresponding author: ar.namjo72@gmail.com

<sup>©2022</sup> Islamic Azad University, Urmia Branch. All rights reserved.

This work is licensed under a Creative Commons Attribution 4.0 International License.

## INTRODUCTION

The most common diseases in small breed dogs include: skin diseases, otitis externa, gastrointestinal diseases, respiratory diseases, lameness, Malassezia yeast infection and some mixed breeds are prone to congenital and inherited diseases [1]. The prevalence of these diseases depends on age, management and maintenance [2]. The secretory structures consist of a series of acini and ducts originating from the outer sheath of the hair follicles [3]. Sebaceous glands are distributed throughout the surface of the hairy skin, especially in the head and neck, and most of them are involved in the metabolism and biosynthesis of androgen hormones [4]. Benign and malignant neoplasms are one of the most common causes of mortality in dogs [5]. Sebaceous gland neoplasms are one of the most common skin tumors in the dogs [6]. This type of neoplasia is the third most common type of skin tumor [7]. Appearance of sebaceous neoplasms includes round, raised, sessile or pedunculated [8], and based on microscopic features, all sebaceous nodular diseases include sebaceous nodular hyperplasia, sebaceous adenoma, sebaceous epithelium, sebaceous adenocarcinoma (well, moderately, and poorly differentiated) that are classified according to their shape features and histopathological appearance [9, 10]. Sebaceous adenoma is a benign neoplasm with irregular sebaceous glands lobules with a less distinct architectural and structural pattern with single or small sebaceous cells and mature and vacuole sebaceous glands, often associated with sebaceous ducts and supported by eosinophilic connective tissue stroma. Benign neoplasm composed of differentiated sebaceous cells containing intracytoplasmic vacuoles and undifferentiated basaloid cells layers are situated at the lobular margin [11]. The pattern of basaloid cell accumulation can be reticular, cribriform plate, or even labyrinth-like pattern [11]. Most studies have indicated that the etiology sebaceous adenoma is likely multifactorial and still not well or poorly understood [12]. But factors associated with the occurrence of this tumor including prolonged exposure to ultraviolet light, low gene expression of estrogen receptor- $\alpha$  and progesterone receptor in the sebaceous glands [13], and systemic disease [8]. Thus, the aim of this study was to evaluate the macroscopic, microscopic and treatment of sebaceous adenoma in mixed breed terrier dogs who had ovariohysterectomized, and also to review the literature on similar cases.

#### **CASE PRESENTATION**

In May 2021, a 5-year-old ovariohysterectomized female Terrier mixed with a weight of 3.7 kg was referred to the veterinary clinic of the Islamic Azad University, Shahrekord Branch with



Figure 1. Solitary yellowish hue 9-mm papule endophytic growth on the calvarium in the right midline of the canine mixed breed terrier.

morphological characteristics of circumscribed, round, solitary yellowish hue papule with a diameter of approximately 9 mm between skin and subcutaneous tissue common border the forehead and calvarium in the right midline and with relatively soft consistency, without base and partial wound surface with slight swelling on the periphery of the tumor with very slow growth (Figure 1). After clinical examination, 2 mg/kg xylazine (2% Alfasan, Worded, Netherlands) and 5 mg/kg ketamine (10% Alfasan, Worded, Netherlands) injections were used intravenously for sedation and analgesia. respectively Surrounding skin lesion was shaved off using an electric and the area was disinfected with 70% alcohol and 2% povidone-iodine. Then, by injection lidocaine around the lesion and fusiform circle incision in the margins around the mass, the nodular lesion was completely

the tumor was observed 6 months after complete resection of the tumor (November 2021).

## Histopathological evaluation

Microscopic characteristics of this tumoral mass was observed in the form of sebaceous lobes with relatively abnormal structure that was non-uniform in size with single or small clusters and mature sebocytes with vacuolated cytoplasm and small hyperchromatic nucleus with nucleus to cytoplasm ratio at a minimum. Undifferentiated peripheral cells in the form of oval, banana-shaped, solitary round or complex colonies with little cytoplasm as a sheet like pattern without mitotic divisions around the sebaceous glands, which were often associated with sebaceous ducts and

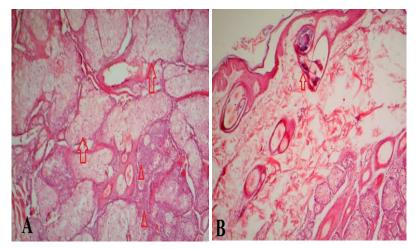

Figure 2. (A) Sebaceous gland adenoma. Well-circumscribed organoid sebaceous lobules in the dermis (arrow) and show varying amounts of immature basaloid cell proliferation at the periphery of each lobule without any nuclear pleomorphism or mitosis (arrowhead). (H&E×100). (B) *Demodex mites* in the hair follicle of skin (arrow) (H&E×40).

and deeply removed with 5 mm margins under aseptic conditions. The incision site was then sutured with non-absorbable suture 1 and the horizontal pattern of the matrix [14]. The tumor sample was placed in 10% formalin buffer for 36 hours. After dehydration, clearing and impregnated with paraffin, 5micron thick sections were cut and stained with hematoxylin and eosin. No recurrence of eosinophilic connective stromal scaffold in the area. There were two or more basaloid cells layers at the around of the mature sebocytes well differentiation lobules. Also, aggregations of undifferentiated basaloid cells were observed between the sebaceous glands and the deep layer of the dermis (Figure 2A). Additionally, within a small number of the follicle's sections of the middle body, parts of demodex were observed. The diagnosis of sebaceous adenoma coincided with demodicosis in this sterilized female dog (Figure 2B).

# DISCUSSION

High-density sebaceous glands are found in the head and neck region which are responsible for the production and secretion an oily or waxy substance, called sebum [15]. When the sebaceous gland reaches a certain size, the secretion is of the holocrine type [16, 17]. Macroscopic observations of sebaceous adenoma revealed partial loss hair of the surface and surrounding of the lesion, fine itching, and mild ulceration which may be associated with sebaceous adenomas. А histopathologic study of this lesion identified the sebaceous lobules in the dermis which were very limited and somewhat symmetrical. Based on the characteristic pathologic features germinative cells with basaloid larger vesicular nuclei at the margine of the lobule and the sebaceous cells are located centrally with a distinctive organoid pattern (Figure 2A). In the deep layers of the dermis, density of aggregate immature basaloid cells without mitotic division was observed that is in conformity with the findings of other studies [18]. The lobules of the sebaceous glands were separated by connective tissue or filaments of epithelial tissue, which is consistent with previous reports [19]. The distinguishing feature of sebaceous adenoma from sebaceous hyperplasia is the proliferation of basaloid cells beyond normal in one to two layers compared to sebaceous hyperplasia [20,21]. In trained dogs, the age of onset of this tumor most commonly occurs in 3 to 18 years old and more males than females. This tumor usually occurs on the eyelid, head, neck, and frontal limb [22]. Although the etiology and pathogenesis of sebaceous gland tumors are not well understood, recent studies have shown that sebaceous glands are one of the target organs for estrogen and androgens and may modulate their function [23]. The absence of hormone receptors (androgen receptors, alpha-beta estrogen, and progesterone) in skin appendages may be a factor in tumor progression or Carcinogenesis processes [24]. The natural expression of alpha estrogen receptors and the expression of all androgens on the sebaceous glands have anti-proliferative Therefore, alpha estrogen effects [25]. receptors play a crucial role in maintaining the physiology of epidermis, dermis, hair follicle and the sebaceous glands [24, 26]. Therefore, ovarian hysterectomy may be a valid reason for the occurrence of sebaceous adenoma in the case under study with reducing the expression of estrogen and androgen receptors. The findings of Kariya et al. (2005) showed that the function of the apocrine and eccrine sweat glands in humans may be affected by steroid sex hormones [24]. Androgens, progesterone and estrogens are predominant nutrients in the growth and physiology of the sebaceous [25]. In the present report, demodex mites have been identified in hair follicles without inflammatory cellular reaction in the dermis but reduction in the number of epidermal cells were observed. Previous studies on sebaceous epithelium have reported the presence of mononuclear inflammatory cells around the sebaceous glands [27-29]. In female laboratory animals, after ovariectomy the melanin content of epidermal melanocytes decreases; many became smaller in size and exhibited shortened dendritic processes [26], that can be one of the factors reducing the thickness of the epidermis due to exposure to ultraviolet radiation. Previous studies have confirmed the recurrence of sebaceous adenoma after incisional biopsy [30].

However, in the present study, six months after complete excisional biopsies of the tumor with a clean margin without radiation therapy or adjuvant therapy, recurrence of sebaceous adenoma was not observed. Therefore, complete resection of the tumor is the best treatment, although this tumor is radiosensitive. Our report is a unique example because sebaceous adenoma was examined by local infection of hair follicles with demodex mites in mixed breed dog after spay. However, the role of demodex mites and low levels of estrogen and progesterone after ovariohysterectomy in the development of skin cell tumors are still unclear.

## ETHICS

Approved.

## **CONFLICT OF INTEREST**

None declared.

#### REFERENCES

- [1] Eunju Kim, Changyong Choe, Jae Gyu Yoo, Sang-Ik Oh, Younghun Jung, Ara Cho, Suhee Kim, Yoon Jung Do. Major medical causes by breed and life stage for dogs presented at veterinary clinics in the Republic of Korea: a survey of electronic medical records. PeerJ. 2018; 6: e5161.
- [2] Hillier A, Craig EG. The ACVD task force on canine atopic dermatitis (I): incidence and prevalence. Veterinary Immunology and Immunopathology. 2001; 81(3–4):147–151
- [3] Hu MS, Borrelli MR, Hong WX, Malhotra S, Cheung ATM, Ransom RC, Rennert RC, Morrison SD, Lorenz HP, Longaker MT. Embryonic skin development and repair. Organogenesis. 2018;14(1):46–63.
- [4] Wen-Chieh Chen1 and Christos C. Zouboulis. Hormones and the pilosebaceous unit. Dermato-Endocrinology.2009: 1:2, 81-86.
- [5] MukaratirwaP S. Prognostic and predictive markers in canine tumours: Rationale and relevance. A review. Veterinary Quarterly.2005; 27(2): 52-64

- [6] Sabattini, S., Bassi, P., & Bettini, G. Histopathological findings and proliferative activity of canine sebaceous gland tumours with a predominant reserve cell population. Journal of comparative pathology. 2015; 152(2-3), 145–152.
- [7] Sabattini S, Scarpa F, Berlato D, Bettini G. Histologic grading of canine mast cell tumor: is 2 better than 3? Vet Pathol. 2015; 52(1):70-73.
- [8] Marques-da-Costa J, Campos-do-Carmo G, Ormiga P, Ishida C, Cuzzi T, Ramos-e-Silva M. Sebaceous adenoma: clinics, dermatoscopy, and histopathology. International journal of dermatology. 2015; 54(6), e200–e202.
- [9] Pe'er J. Pathology of eyelid tumors. Indian journal of ophthalmology. 2016; 64(3), 177– 190.
- [10] Sula MJ. Tumors and tumorlike lesions of dog and cat ears. Vet Clin North Am Small Anim Pract. 2012;42(6):1161-1178.
- [11] Misago N, Mihara I, Ansai S, Narisawa Y. Sebaceoma and related neoplasms with sebaceous differentiation: a clinicopathologic study of 30 cases. American Journal of dermatopathology. 2002;24(4):294-304.
- [12] Reinhart J, James WD. Sebaceous adenoma in the setting of immunosuppression for kidney transplantation. JAAD Case Rep. 2019; 5(9):818-820.
- [13] Ginel PJ, Lucena R, Millan Y, Gonzalez-Medina S, Guil S, Garcia-Monterde J, de los Monteros AE, de las Mulas JM. Expression of oestrogen and progesterone receptors in canine sebaceous gland tumours. Vet Dermatol. 2010; 21(3): 297-302.
- [14] Pardasani AG, Leshin B, Hallman JR, White WL. Fusiform incisional biopsy for pigmented skin lesions. Dermatol Surg. 2000; 26(7):622-624.
- [15] Makrantonaki E, Ganceviciene R, Zouboulis C. An update on the role of the sebaceous gland in the pathogenesis of acne. Dermatoendocrinol. 2011;3(1):41-49.
- [16] de Vicente Rodríguez JC, Fresno Forcelledo MF, González García M, Aguilar Andrea C. Sebaceous adenoma of the parotid gland. Med Oral Patol Oral Cir Bucal. 2006;11(5):E446-8.
- [17] Stålhammar G, Elmberger G. Sebaceous epithelial-myoepithelial carcinoma of the parotid gland: a case report of a new histologic variant. Ann Diagn Pathol. 2014;18(4):248-252.

- [18] Ansai SI. Topics in histopathology of sweat gland and sebaceous neoplasms. J Dermatol. 2017; 44(3):315-326.
- [19] Prioleau PG, Santa Cruz DJ. Sebaceous gland neoplasia. J Cutan Pathol. 1984; 11(5):396-414.
- [20] Shalin SC, Lyle S, Calonje E, Lazar AJ. Sebaceous neoplasia and the Muir-Torre syndrome: important connections with clinical implications. Histopathology. 2010;56(1):133-147.
- [21] Lazar AJ, Lyle S, Calonje E. Sebaceous neoplasia and Torre-Muir syndrome. Curr Diagn Pathol. 2007; 13(4):301-319.
- [22] Goldschmidt MH. Sebaceous and hepatoid gland neoplasms of dogs and cats. Am J Dermatopathol. 1984; 6(3):287-293.
- [23] Makrantonaki E, Ganceviciene R, Zouboulis C. An update on the role of the sebaceous gland in the pathogenesis of acne. Dermatoendocrinol. 2011; 3(1):41-49.
- [24] Kariya Y, Moriya T, Suzuki T, Chiba M, Ishida K, Takeyama J, Endoh M, Watanabe M, Sasano H. Sex steroid hormone receptors in human skin appendage and its neoplasms. Endocr J. 2005;52(3):317-325.
- [25] Ginel PJ, Lucena R, Millán Y, González-Medina S, Guil S, García-Monterde J, de los Monteros AE, de las Mulas JM. Expression of oestrogen and progesterone receptors in canine sebaceous gland tumours. Vet Dermatol. 2010;21(3):297-302.
- [26] Thornton MJ. The biological actions of estrogens on skin. Exp Dermatol. 2002;11(6):487-502.
- [27] Pullet, L.T., Stannard, A.A.: Tumor of the Skin of Soft Tissues. In: Moulton J.E., Ed. Tumors in Domestic Animals. 3rd ed., University of California Press, California. 1990; 23-87.
- [28] Karincaoglu Y, Bayram N, Aycan O, Esrefoglu M. The clinical importance of demodex folliculorum presenting with nonspecific facial signs and symptoms. J Dermatol. 2004;31(8):618-626.
- [29] Dhingra KK, Saroha V, Gupta P, Khurana N. Demodex-associated dermatologic conditions--A coincidence or an etiological correlate. Review with a report of a rare case of sebaceous adenoma. Pathol Res Pract. 2009; 205(6):423-426.
- [30] Jakab C. Histopathological analysis of tumours of the sebaceous gland in spaniels. Kisallat Praxis. 2003; 4: 36-38.